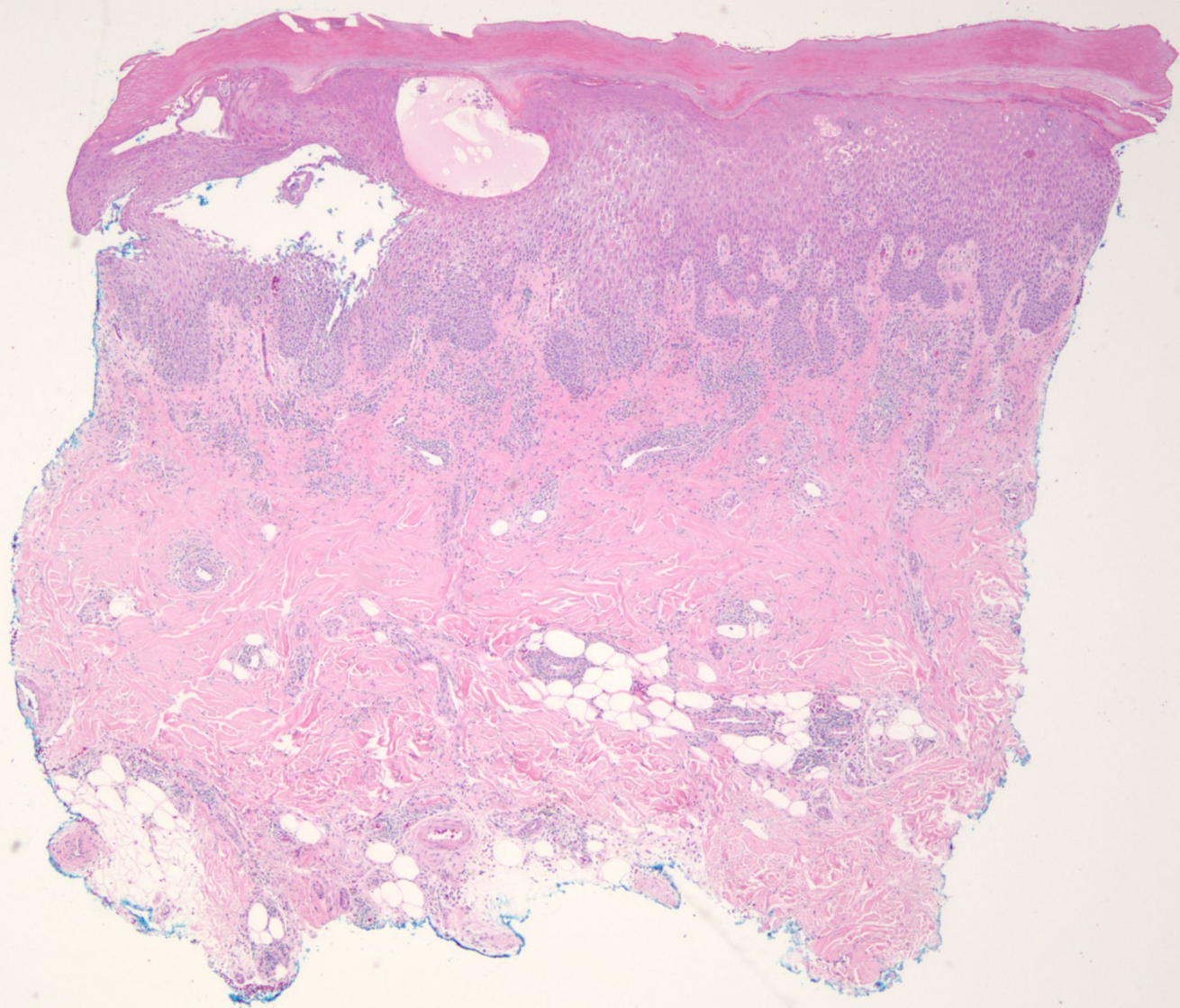
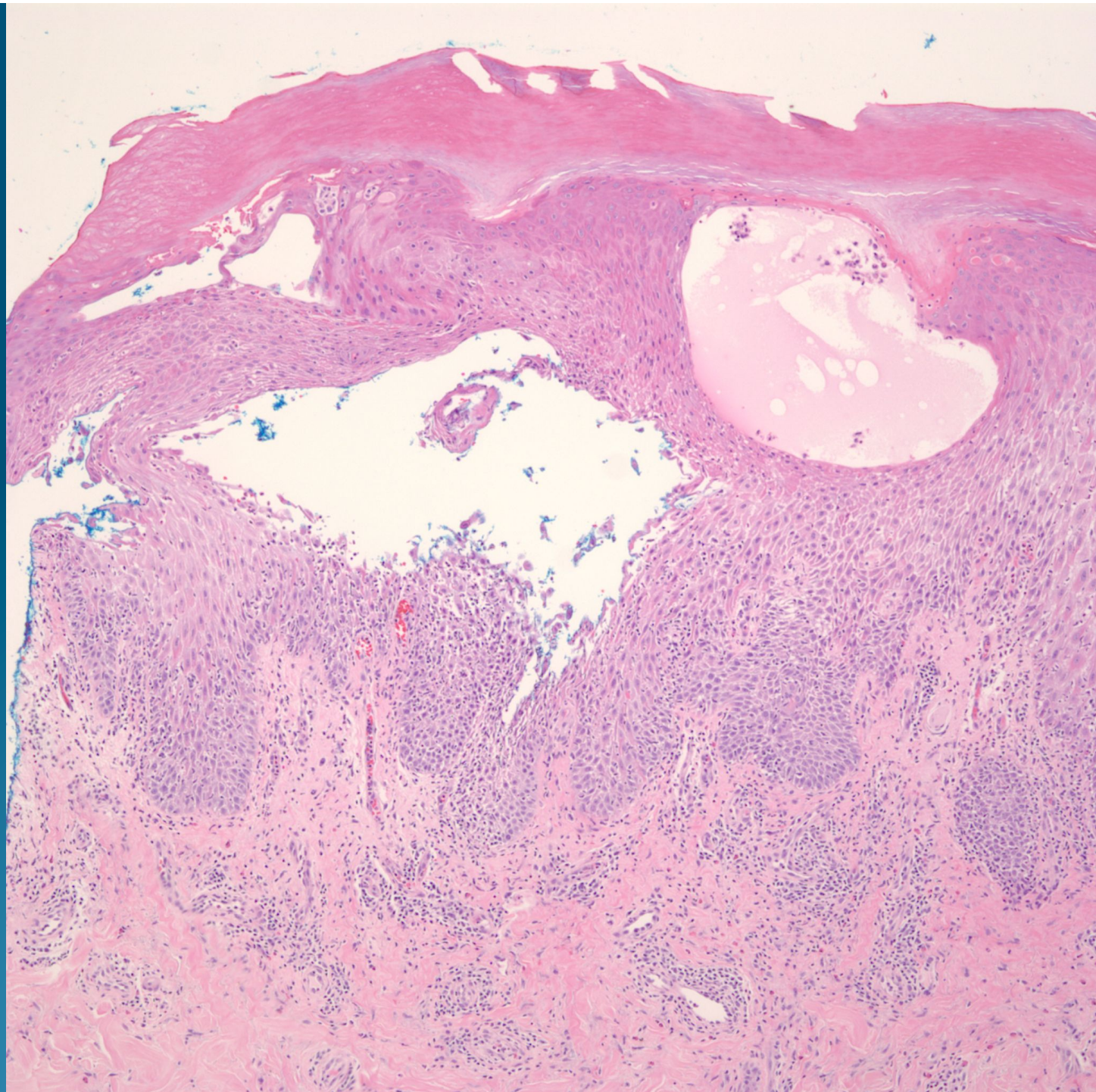
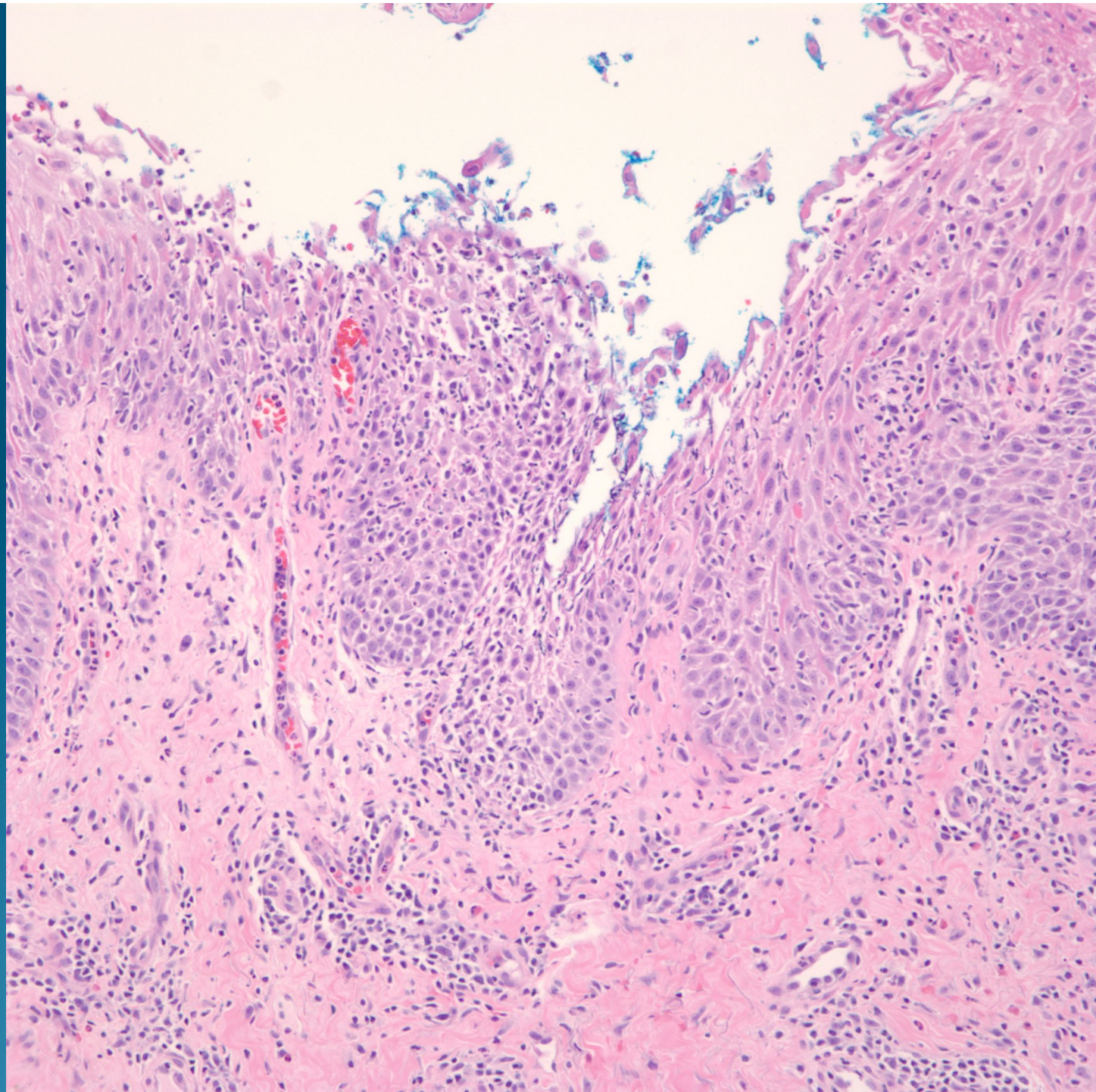
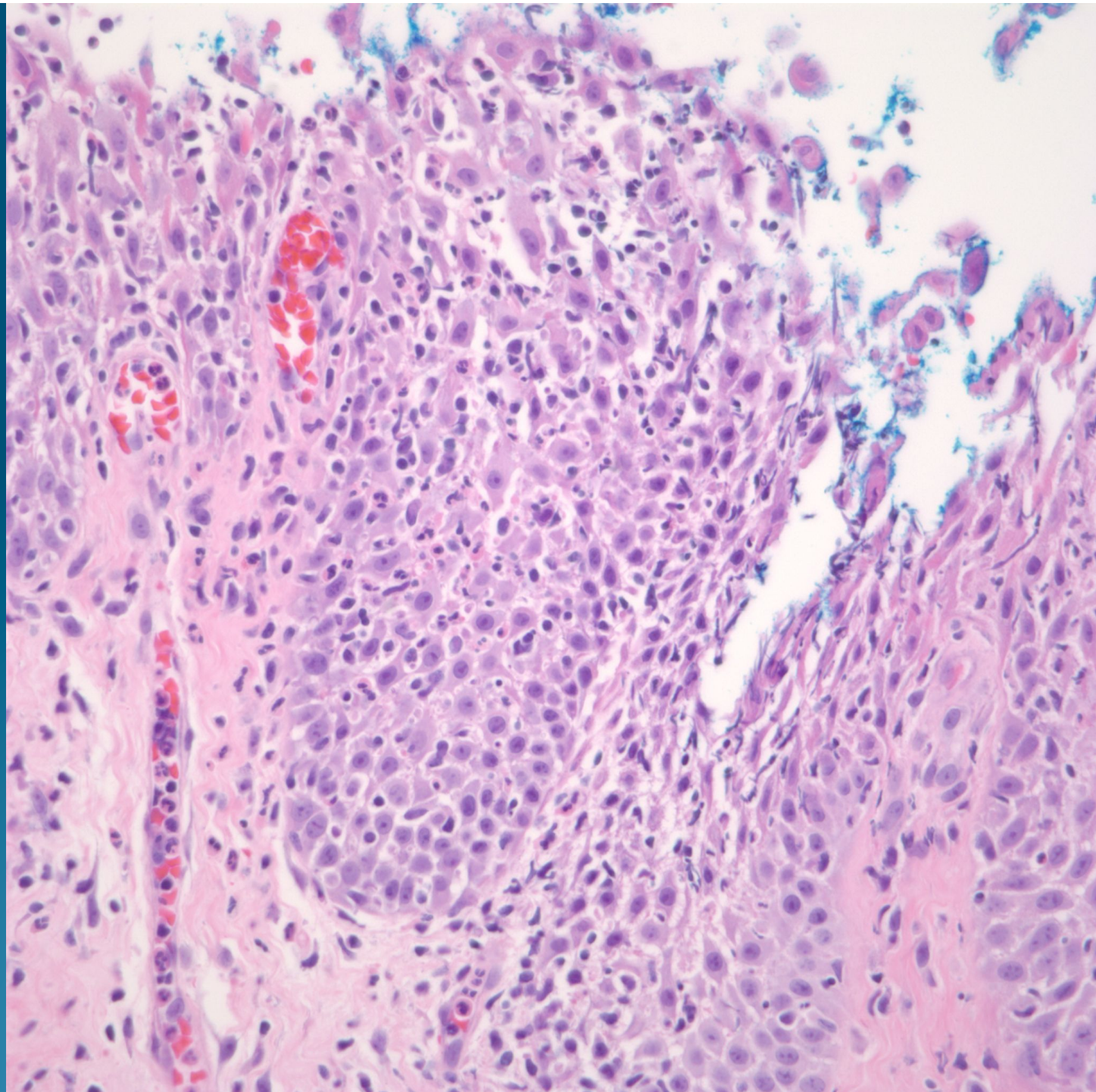
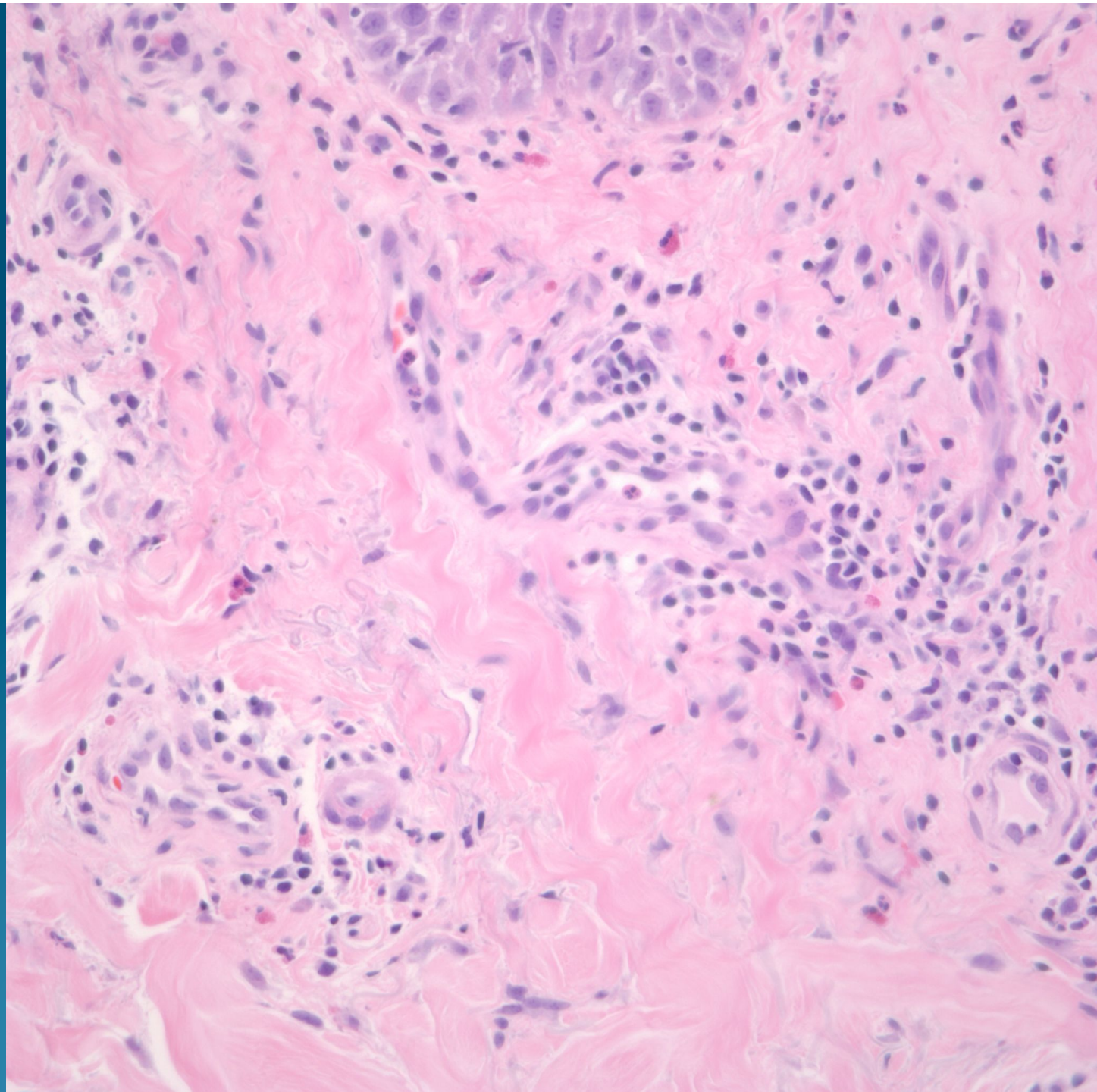












IgA Pemphigus

Notes

- DIF showed intercellular IgA deposits

Intraepi-
dermal
pustules

Intraepi-
dermal
acantho-
lysis

Dermal
eosino-
philia

